

MAPCON 2018 E-CASES

E-CASE 01

BARC Hospital, Mumbai

E-CASE 01

20 year female, complaints of right cervical swelling since 15 days.

On examination, palpable right cervical lymph node 2x 1 cm.

Trucut biopsy done.



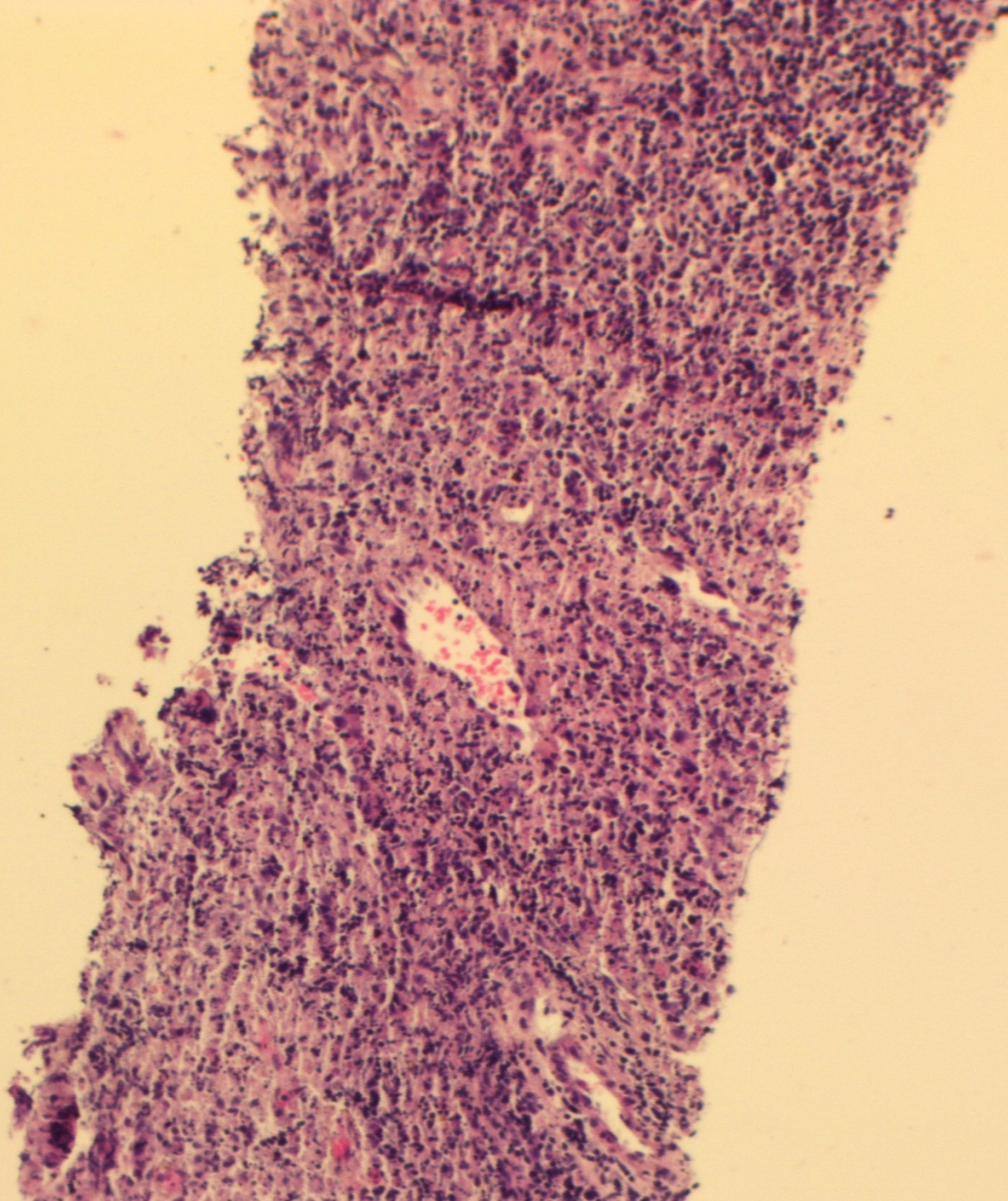

H & E: x 40,
x 100



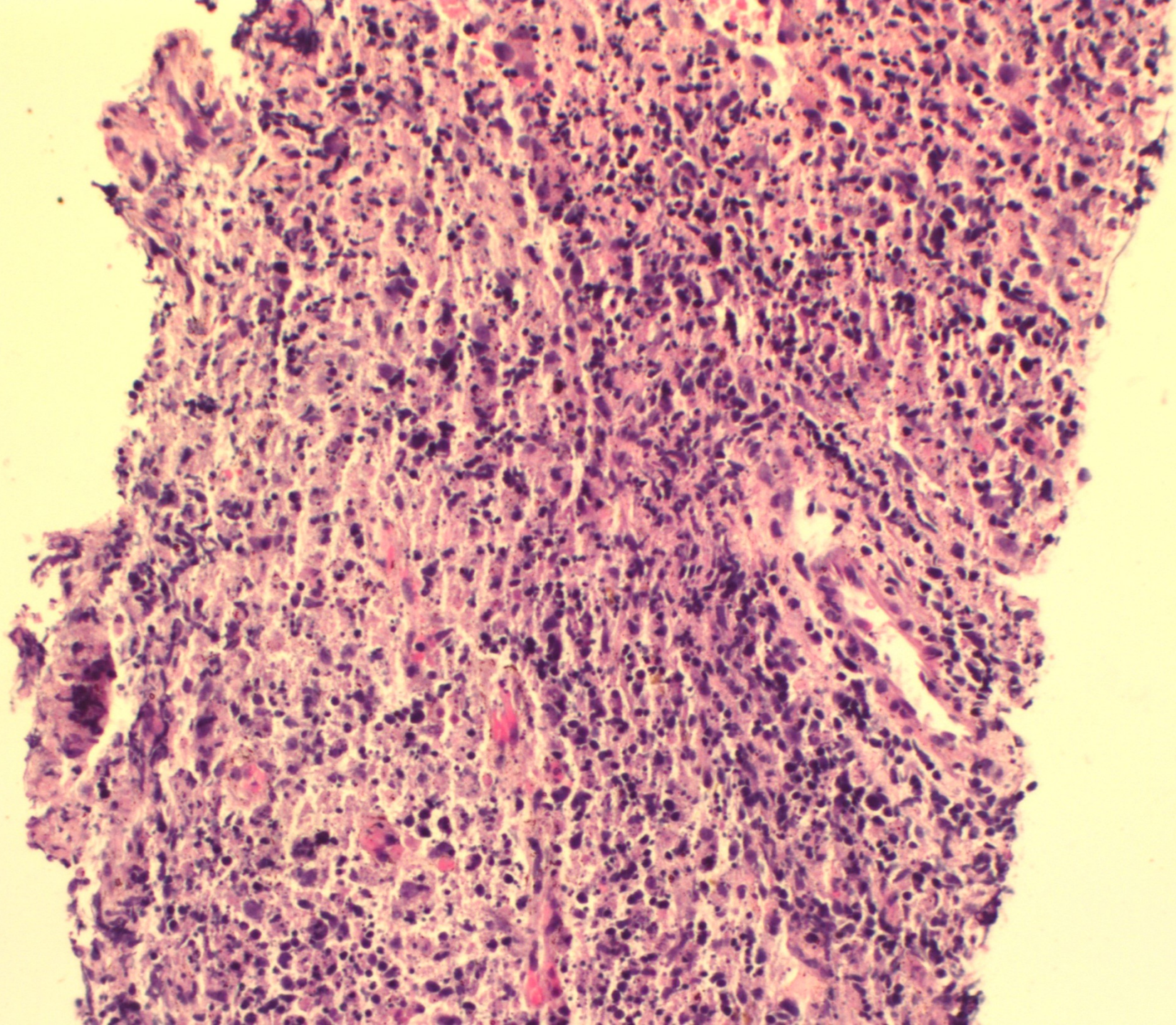

H & E, x 200



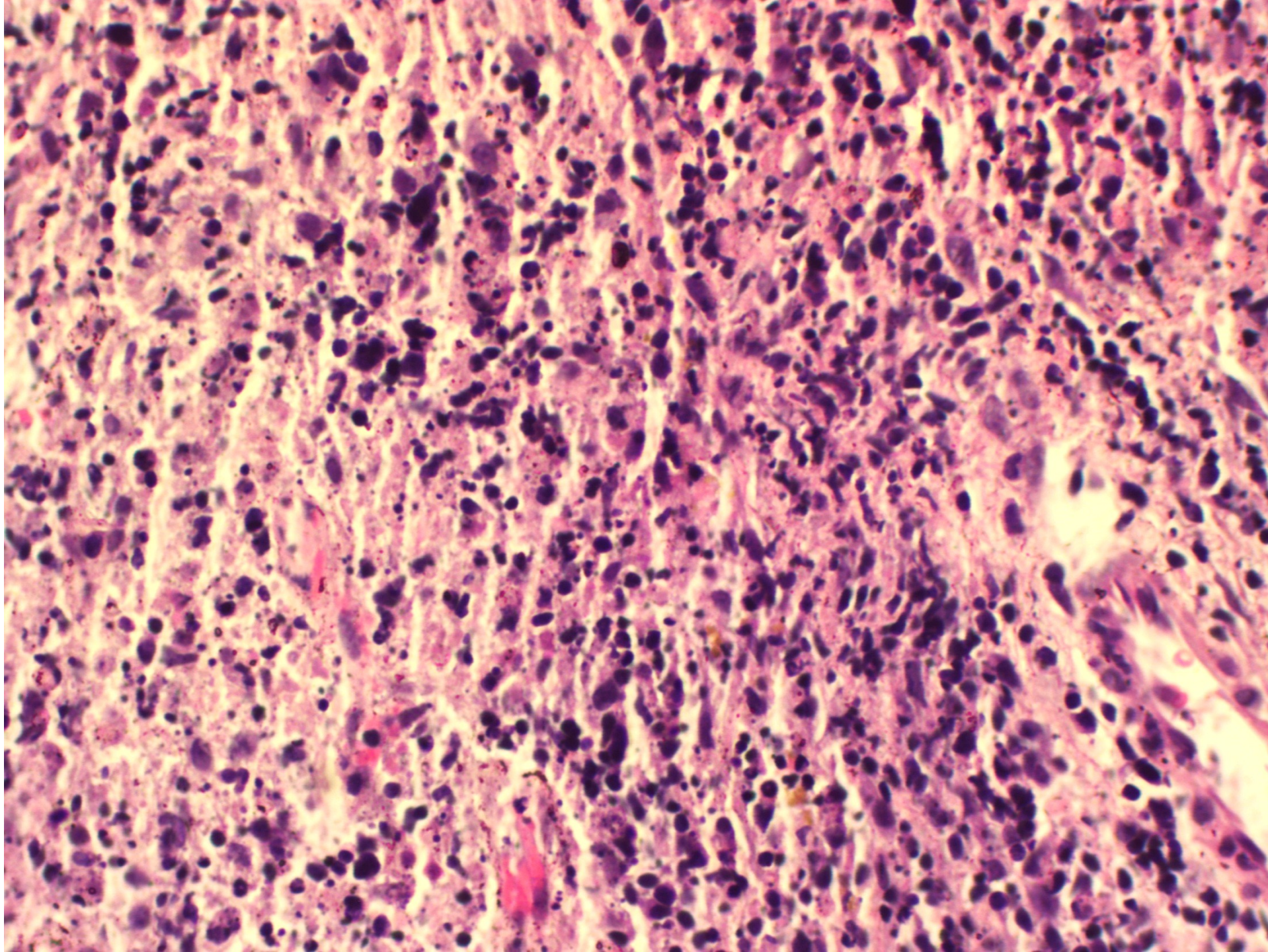

H & E, x 400

Diagnosis ??